

**ANAESTHETIC AND SURGICAL MANAGEMENT OF EPULIS IN A BLACK BEAR *SELENARCTOS THIBETANUS*
- A CASE REPORT**

V.K. Sharma, N.S. Jadon and Sarvesh Kumar

Main article in Zoos' Print Journal 22(6): 2735; Manuscript 1673; ©Zoo Outreach Organisation; www.zoosprint.org



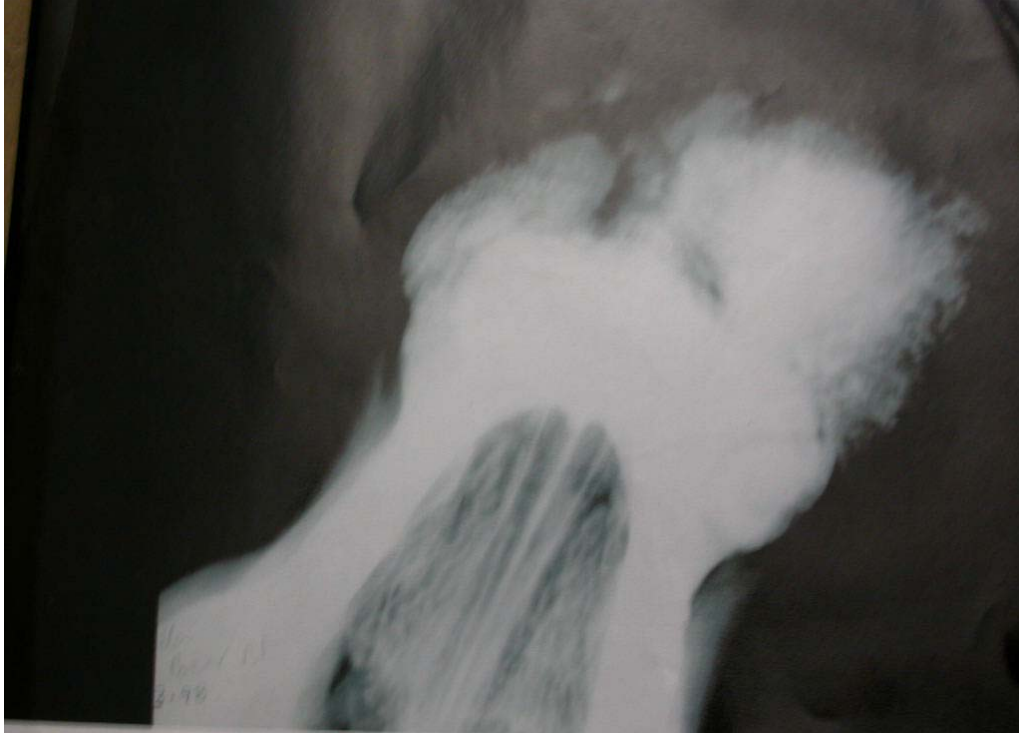

Image 1. Radiographic appearance of epulis in a Sloth Bear

