

**A NOTE ON AN OUTBREAK OF FOOT AND MOUTH DISEASE IN CAPTIVE NILGAI *BOSELAPHUS TRAGOCAMELUS***  
**K.Sujatha and Ch. Srilatha**

*Main article in Zoos' Print Journal 22(6): 2733; Manuscript 1602; ©Zoo Outreach Organisation; www.zoosprint.org*



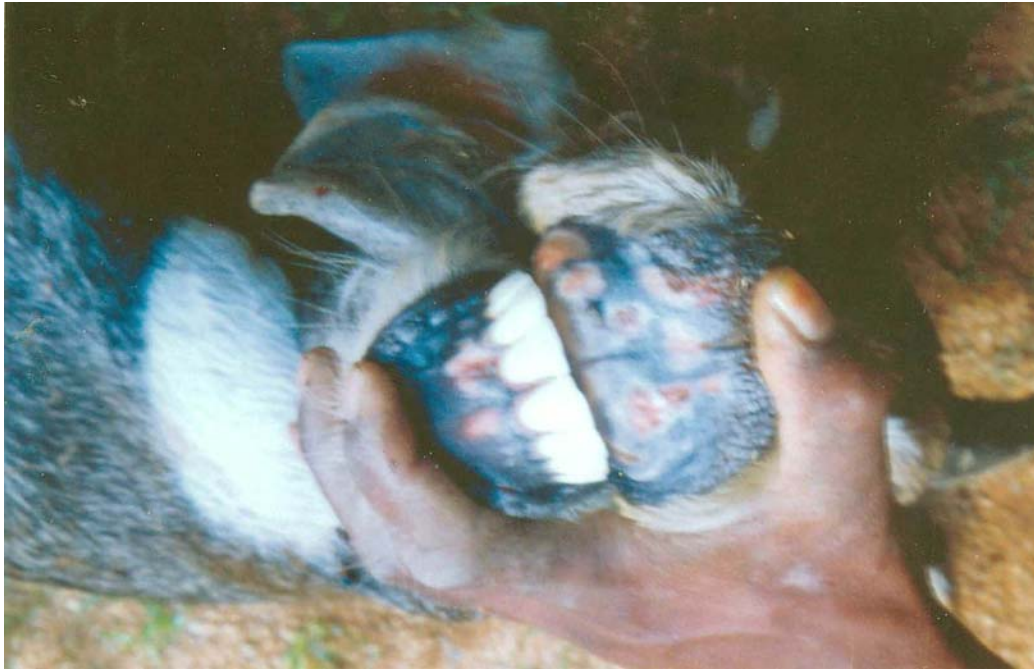

***Image 1. Oral cavity of FMD infected Nilgai showing ulcers on gums and dental pad***

