

TREATMENT OF AN INJURED INDIAN COBRA (*NAJA NAJA*)

T.K. Pattnaik, I. Nath, V.S.C. Bose, P.S. Parbathamma, J.K. Das and S.S. Lenka

Main article in Zoos' Print Journal 22(12): 2954; Manuscript 1748; ©Zoo Outreach Organisation; www.zoosprint.org



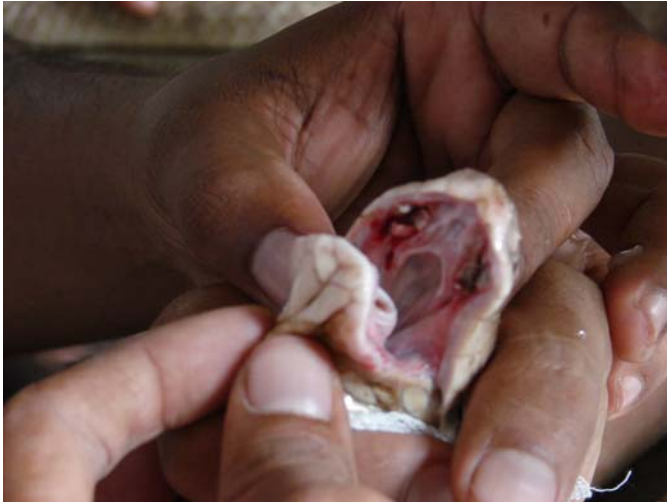

Image 1. Fangs absent with deep wounds



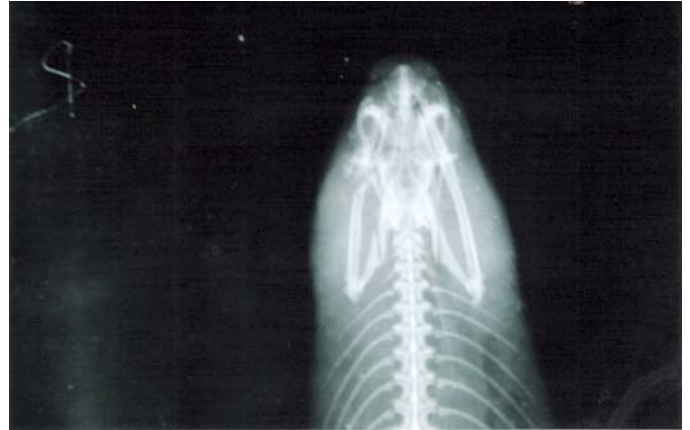

Image 2. dorso-ventral radiograph



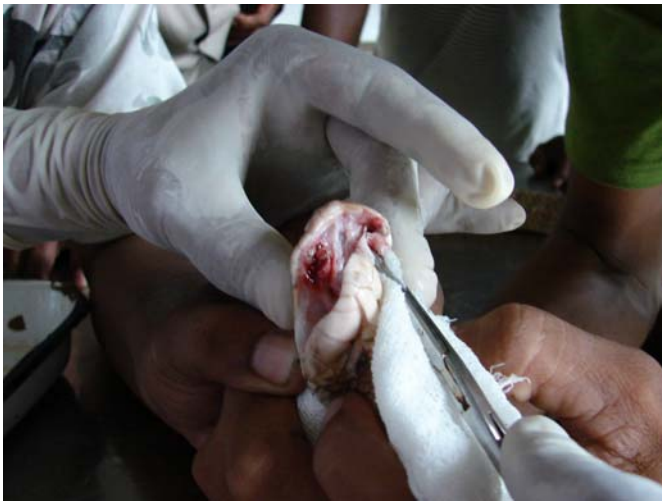

Image 3. The wounds being cleaned with sterile gauze



Image 4. Pipe feeding

