

HISTOPATHOLOGICAL STUDY IN AILING PIGEONS OF NAGPUR CITY

C.G. Panchbhai, A.M. Rode, D.B. Sarode, N.P. Dakshinkar, G.R. Bhojne and A.G. Bhandarkar

Main article in Zoos' Print Journal 22(12): 2953; Manuscript 1713; ©Zoo Outreach Organisation; www.zoosprint.org



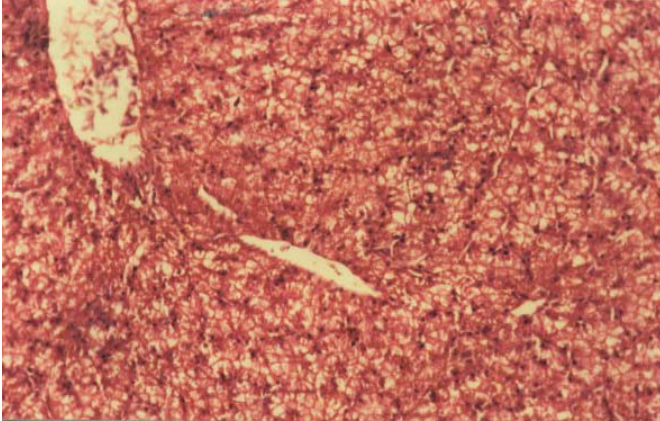

Image 1. Section of liver showing vacuolar degenerative changes in hepatocytes (100 X)

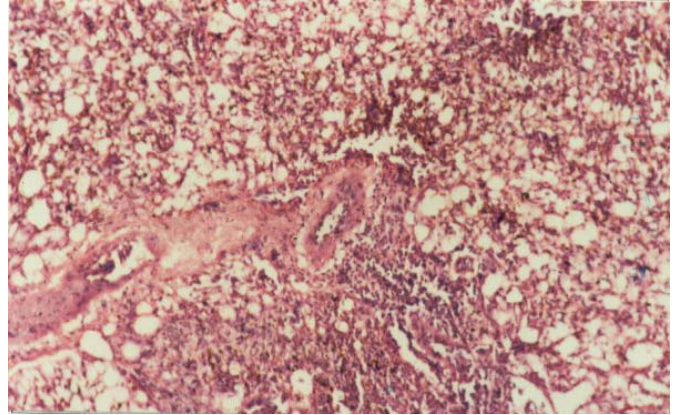

Image 2. Section of liver showing necrosis and infiltration of leucocytes in necropsied area (200 X)

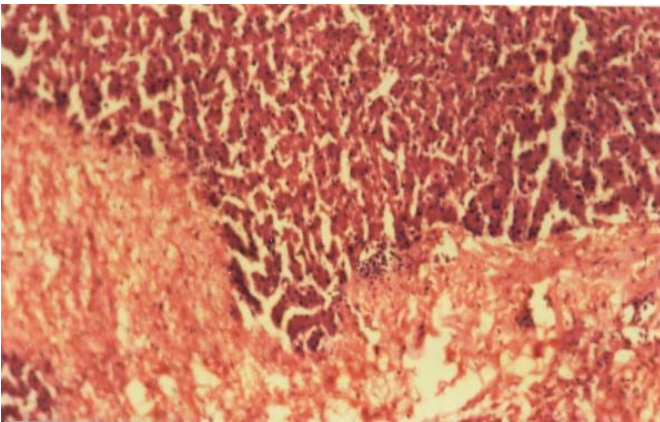

Image 3. Section of liver showing necrotic area with replacement fibrosis in liver parenchyma (200 X)

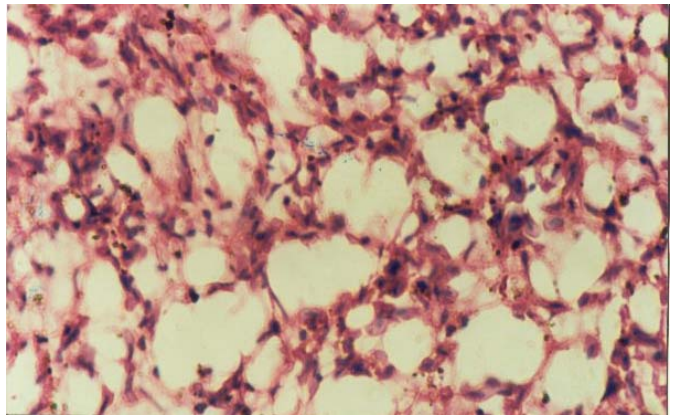

Image 4. Section of lung showing congestion of the pulmonary capillaries (200 X)

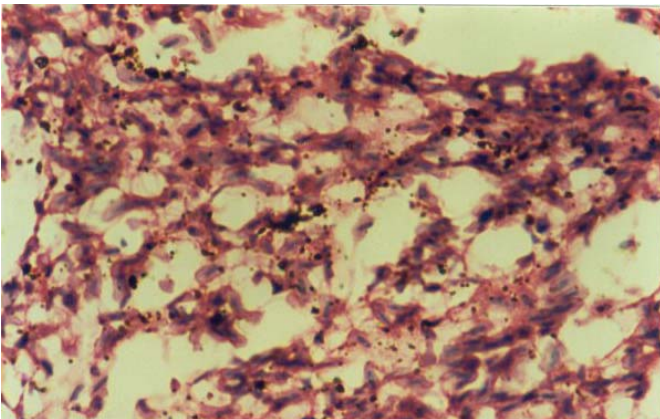

Image 5. Section of lung showing carbon particles (Anthracosis) (200 X)

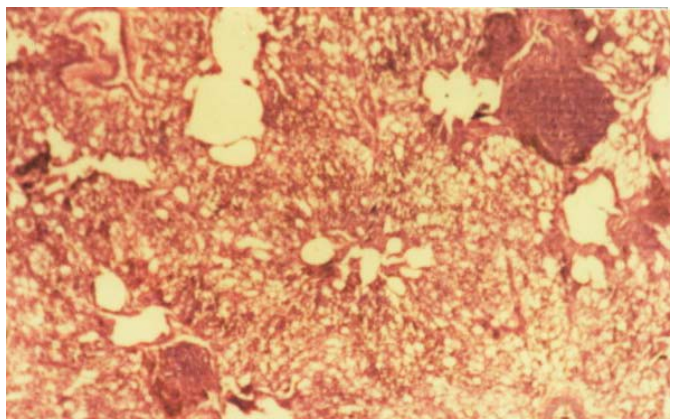

Image 6. Section of lung showing aggregation of leucocytes and necrosis indicating pneumonia