

**TAIL AMPUTATION IN INDIAN SPECTACLED COBRA (*NAJA NAJA*) - A CASE STUDY**  
**S.S. Jadhav, D.S. Disale and S. Mukherjee**

*Main article in Zoos' Print Journal 22(12): 2950; Manuscript 1789; ©Zoo Outreach Organisation; www.zoosprint.org*



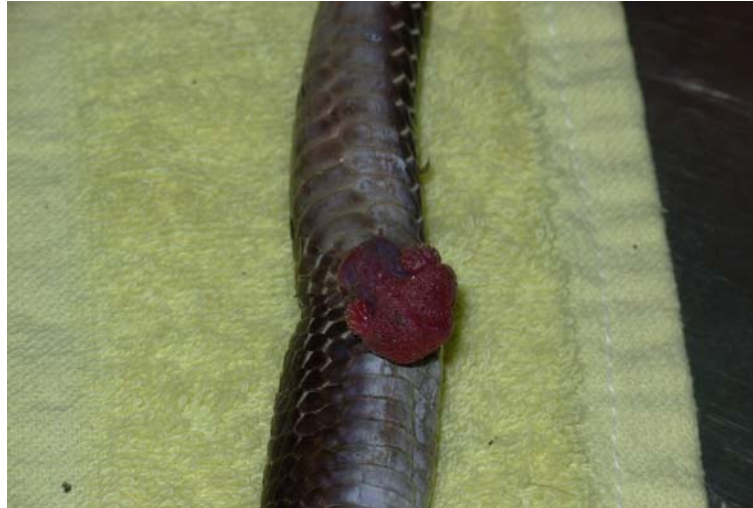

**Image 1. Prolapse of hemipenis**



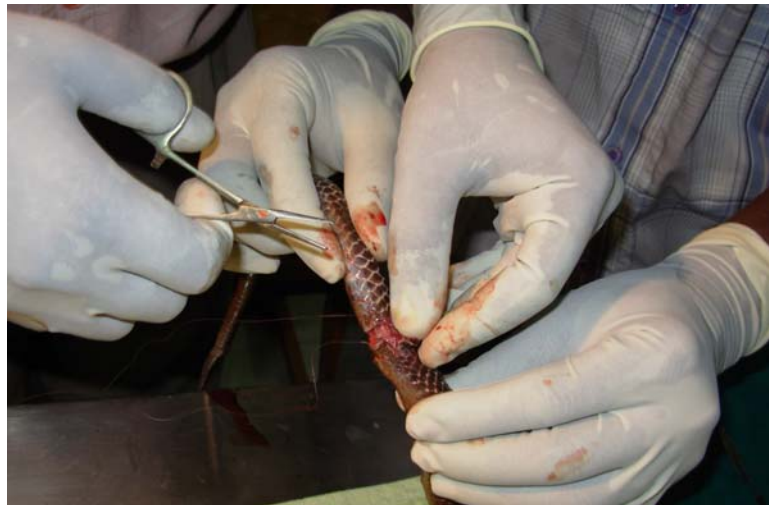

**Image 2. Skin dissected bluntly**



**Image 3. Complete healing of wound**

