

**PREDATION BASED FATAL PERITONITIS IN A ROYAL BENGAL TIGER**

**J.L. Singh, D. Swaroop, M. Patel and L.K. Sanwal**

*Main article in Zoos' Print Journal 20(10): 2439-2440; Manuscript 1480; ©Zoo Outreach Organisation; www.zoosprint.org*



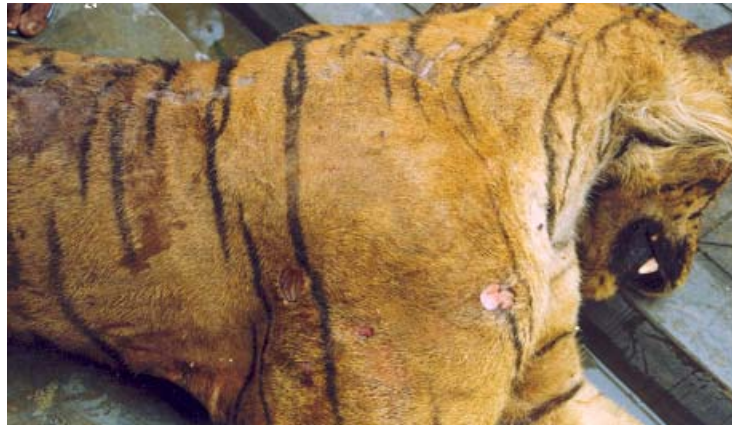

*Image 1. Ailing tiger showing maggotted wounds all over the body*



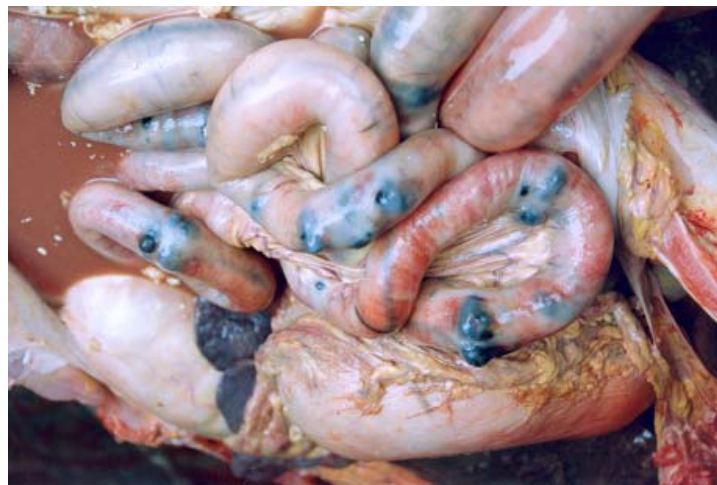

*Image 2. Punctured intestines and ballooning of intestinal loops on necropsy*



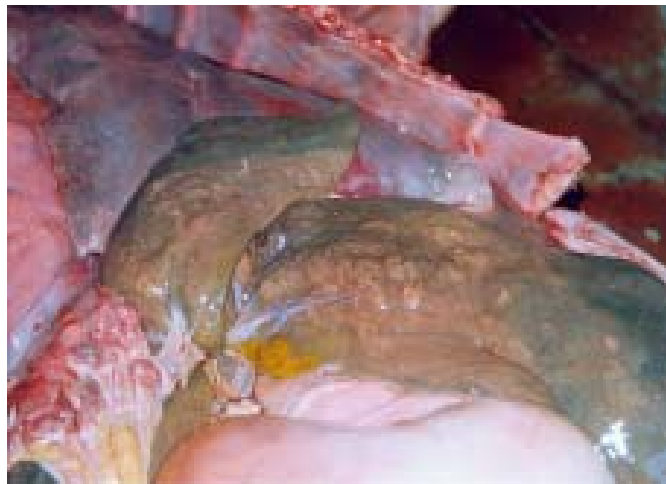

*Image 3. Post mortem of tiger demonstrating severe congestion in different visceral organs*

