

BILATERAL CORNEAL OPACITY IN A LEOPARD *PANTHERA PARDUS*

I. Nath, V.S.C. Bose, S.K. Panda, M.R. Das, U.K. Mishra and P.K. Roy

Main article in Zoos' Print Journal 20(10): 2438; Manuscript 1467; ©Zoo Outreach Organisation; www.zoosprint.org



Image 1. Photograph showing blind leopard being radiographed without tranquilization. Respiratory distress marked by open mouth breathing and tongue protrusion.



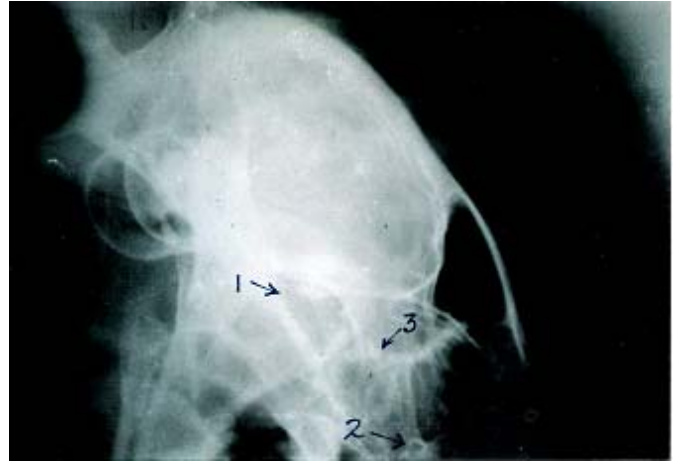

**Image 2. Skia gram showing
1 - Orbital plexus with decreased density; 2 - Radio-dense cornea; 3 - Thickened cribriform plate**

