

CASTRATION IN A COMMON MONGOOSE *HERPESTES EDWARDSI*

I. Nath, T.K. Pattnaik, V.S.C. Bose, M.R. Das and S.K. Panda

Main article in Zoos' Print Journal 21(11): 2466; Manuscript 1553; ©Zoo Outreach Organisation; www.zoosprint.org



Image 1. Showing administration of anaesthesia using insulin syringe



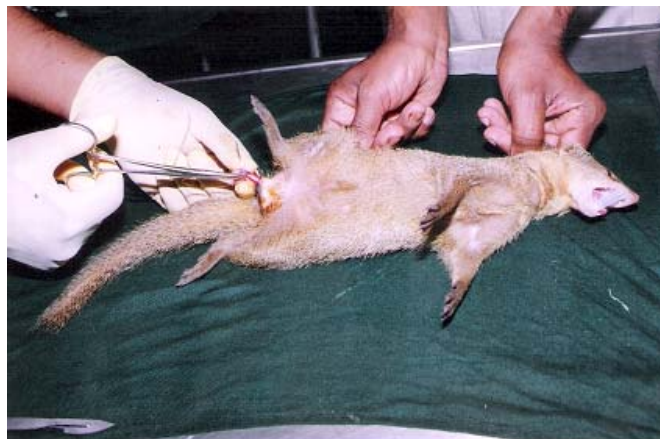

Image 2. Showing open method of castration through scrotal incision. A cover of hypodermic needle cut at its closed end is used as mouth gag



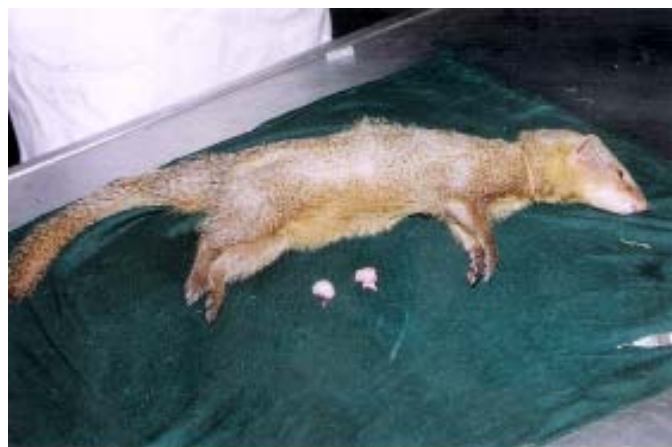

Image 3. Showing castrated mongoose

