

VENTRAL HERNIOPLASTY IN A LION (*PANTHERA LEO*) - A CLINICAL REPORT
D.B. Patil, N.H. Kelawala, C.H. Bhuva, R.G. Jani, R.H. Hirpara and R. Katara

Main article in Zoos' Print Journal 20(5): 1878; Manuscript 1224; © Zoo Outreach Organisation; www.zoosprint.org



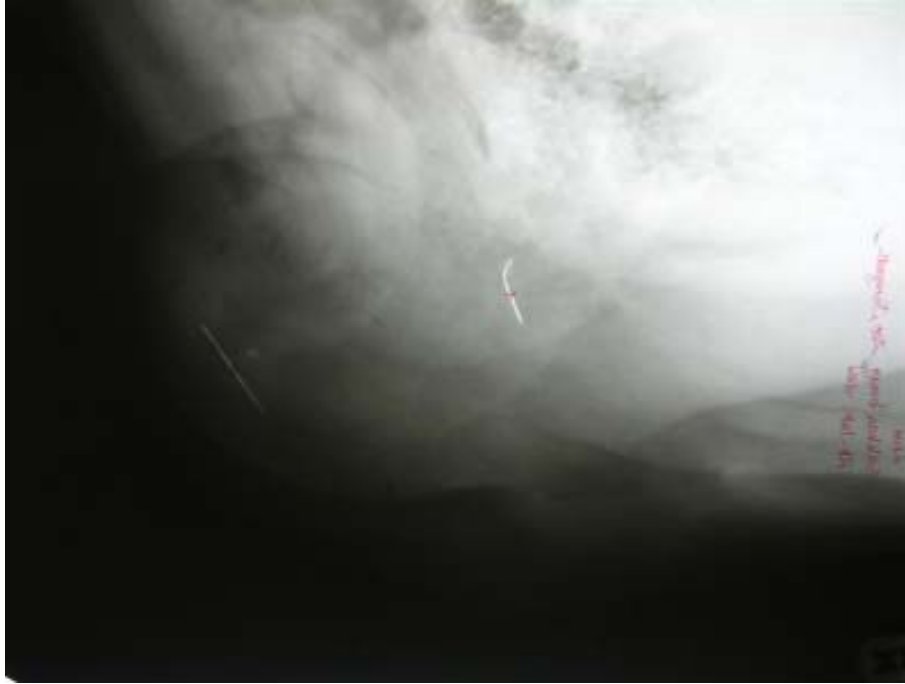

Image 1. Radiograph depicts presence of linear foreign bodies in the ventral herniated mass of a lion.

