

**MACROMORPHOLOGY OF HARD PALATE OF ADULT WHITE BENGAL TIGER (*PANTHERA TIGERS*)**

**M. Sarma, S.N. Kalita, K.B. Dev Choudhury, A. Chakraborty and K.K. Sarma**

*Main article in Zoos' Print Journal 20(5): 1858; Manuscript 1103; © Zoo Outreach Organisation; www.zoosprint.org*

---



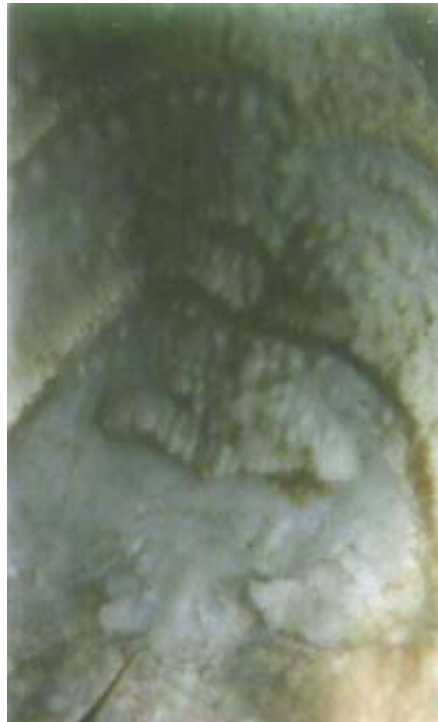

***Image 1. Photograph of hard palate of white Bengal tiger showing 6<sup>th</sup> (A), 7<sup>th</sup> (B) and 8<sup>th</sup> (C) pair of palatine ridges with thin blunt eminences caudally directed and cornified papillae between the ridges.***

