

AMPUTATION OF TAIL IN A PALM CIVET (*VIVERRICULA INDICA*) UNDER XYLAZINE AND KETAMINE ANAESTHESIA
R. Thirumurugan, K. Senthilkumar and K. Devaki

Main article in Zoos' Print Journal 19(12): 1721-1722; Manuscript 1156; © Zoo Outreach Organisation; www.zoosprint.org



Image 1. The anaesthetized Palm Civet Cat



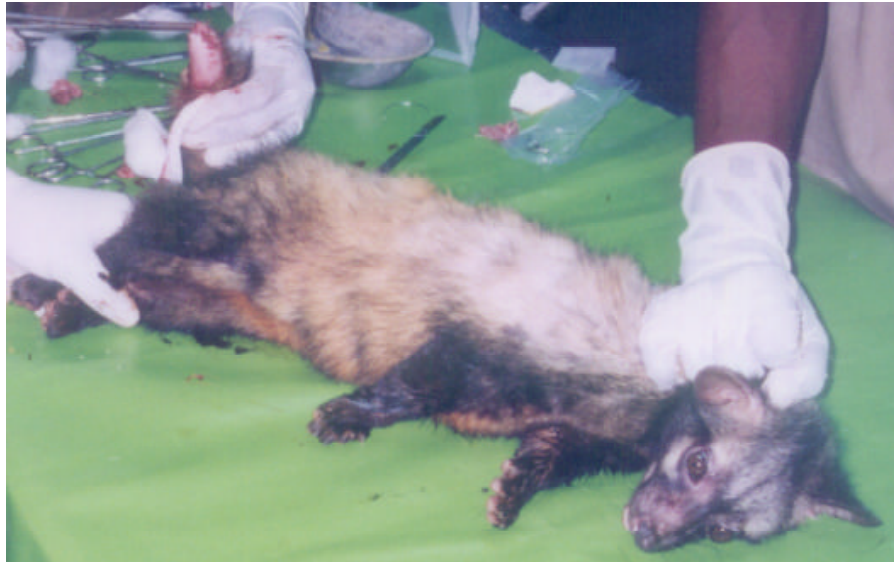

Image 2. Palm Civet Cat during the surgery

